Adenosquamous Carcinoma of Head of the Pancreas: A Case Report

Shanthi Vissa¹, Rukmangadha Nandyala², Siva Kumar Vulavala³, G. Swyritha⁴

^{1,3}Associate Professor, Department of Pathology, Sri Venkateswara Institute of Medical Sciences, Tirupati, Andhra Pradesh, India

²Professor and HOD, Department of Pathology, Sri Venkateswara Institute of Medical Sciences, Tirupati, Andhra Pradesh, India

⁴Senior Resident, Department of Pathology, Sri Venkateswara Institute of Medical Sciences, Tirupati, Andhra Pradesh, India

Corresponding Author: Shanthi Vissa

DOI: https://doi.org/10.52403/ijrr.20221002

ABSTRACT

Adenosquamous carcinoma is a rare variant of exocrine pancreatic neoplasm characterized by both squamous adenomatous components. It has aggressive behavior with poor prognosis. We report a case of adenosquamous carcinoma of pancreas in a 39-year-male presenting with pain in epigastric and hypochondrium region. Clinical diagnosis of chronic pancreatitis with calculi in the main pancreatic duct was made which histopathological diagnosis revealed a lesion in pancreas with morphological adenosquamous carcinoma.

Key words: Pancreas, Adenosquamous carcinoma, Aggressive tumor

INTRODUCTION

Majority of pancreatic malignant neoplasms are invasive ductal carcinomas and have poor prognosis. Pancreatic adenosquamous carcinoma is an unusual variant which is also referred to as adenoacanthoma. mucoepidermoid carcinoma, mixed squamous and adenocarcinoma. Among the exocrine pancreatic tumors, incidence of adenosquamous carcinoma is estimated to be between 0.38% to 10% [1]. These tumors are aggressive with less favorable prognosis. Risk factors for adenosquamous carcinoma are alcohol consumption, tobacco, chronic pancreatitis, genetic predisposition such as p53, ATM, DALB2, BRCA2 [2]. We report a case of pancreatic adenosquamous carcinoma in 39-year-male patient due to its rarity of occurrence

CASE REPORT

A 39-year-male patient came with complaint of pain in the epigastric and right hypochondrium region for 3 months. Pain was radiating to back. No history of altered bowel or bladder habits. Patient is not a known hypertensive or diabetic.

Routine hematological investigations were with in normal limits. Post prandial blood glucose level was 240mg/dL and fasting blood glucose level was 100mg/dL. Serum SGPT, creatinine, urea, potassium, albumin, total protein, bilirubin, SGOT were normal. Serum sodium was 132mmol/L and alkaline phosphatase was 38IU/L. Drain fluid amylase was 47IU/L.

On real-time B-mode Ultrasound scan of abdomen pancreas appeared atrophic. Calculous of size 2.1X0.7cms was noted in the main pancreatic duct near head region causing upstream dilation of duct with maximum caliber of the duct measuring 1.8cms in the body region. Clinical on diagnosis ultrasound and abdomen was chronic pancreatitis with dilated main pancreatic duct and multiple calcifications. During surgical exploration 3X3cms hard mass was found in the head of the pancreas with multiple large hard stones in duct all along the gland and Whipples resection was performed. We received distal gastrectomy along with pancreaticoduodenectomy specimen. Cut section of distal portion of stomach and duodenum appeared normal. Cut section of pancreas showed ill circumscribed gray white lesion measuring 5.5X2.6X3cm in the head and uncinate process (Figure 1). Microscopic examination revealed lesion with cuboidal to polyhedral tumor cells arranged in glandular pattern and sheets (Figure 2). Tumor cells were having round to oval with prominent nucleoli abundant eosinophilic cytoplasm (Figure 3). Perineural invasion was seen (Figure 4). Depending upon the morphological features histopathological diagnosis adenosquamous carcinoma of pancreas was given. Also received 13 lymph nodes which showed only reactive hyperplasia. Pathologic stage classification was pT3N0.

Figure 1: Gray white lesion in pancreas with attached intestine and gall bladder

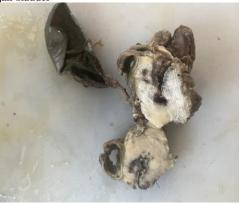

Figure 2: Tumor cells arranged in glandular pattern (H&E, X100)

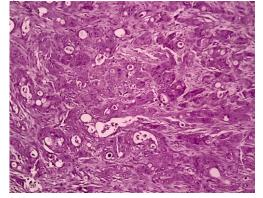

Figure 3: Nests of tumor cells showing squamous differentiation (H&E,X100)

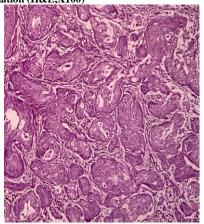

Figure 4: Tumor cells showing perineural invasion (H&E.X400)

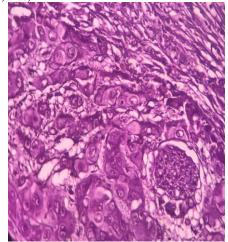

DISCUSSION

According to the literature first case of adenosquamous carcinoma was reported by Herxheimer in 1907 and he referred the lesion as "Cancroide". [3] Pancreatic adenosquamous carcinoma is a rare aggressive tumor which is defined as ductal adenocarcinoma mixed with at least 30% of squamous malignancy [4].

In pancreas squamous metaplasia has been reported in 17% to 48% of cases in autopsy studies. Squamous metaplasia may be found in benign pancreatic cyst wall, chronic pancreatitis and in the main pancreatic duct following stent placement [4].

The pathogenesis of adenosquamous carcinoma is not clearly known. But several theories have been proposed. One such theory is that chronic pancreatitis produces chronic inflammation which leads to squamous metaplasia of ductal cells and the

adenosquamous carcinoma arises from these metaplastic cells [5]. Another theory is collision theory which proposed that 2 distinct neoplastic population of cells arising independently and then subsequently combine to form adenosquamous carcinoma Third theory suggested [6]. adenosquamous carcinoma arises from pluripotent ductal cells which are capable of malignant differentiation either to squamous cell carcinoma or adenocarcinoma and then combine later giving rise to adenosquamous carcinoma [7]. In the studies done by Yeung V et al (2015) BRCA 1 and 2 mutations were found in some cases of adenosquamous carcinoma. [8]

Clinical presentation was similar to that of primary pancreatic adenocarcinoma. Patient presents with weight loss, anorexia, pain abdomen and with or without jaundice [5]. Computerized tomography (CT) imaging may be helpful in diagnosis. CT imaging showing large infiltrative lesions with the presence of central necrosis is suggestive of adenosquamous carcinoma of pancreas [4]. Kuji et al in his study suggested that Gallium -67 citrate scintigraphy may help in detecting these lesions as they relatively take Gallium-67 and can be visualized by nuclear scanning. [9] On endoscopic ultrasound, lesion appears as hypoechoic solid lesion which is not well defined.[10] Procore biopsy needles are superior than the conventional needles for the diagnosis of pancreatic tumors. [11]

Borazanci et al (2015) in his study on 23 patients described that adenosquamous carcinoma shows squamous cell carcinoma more focally and peripherally located in the tumor, whereas adenocarcinoma component is seen in center of tumor. Transitional zone is present where glandular component blends into the squamous component. [2] In our case also, squamous component was predominantly seen at the periphery and adeno component was present at the center of the lesion. On immunohistochemistry, tumor cells will be positive for CK5/6, CK7, p40, p63 and negative for CK20, p16, CDX2 and p53. [5]

Treatment modality for this aggressive tumor is still unclear. Hsu J et al suggested that survival rate of the patients with adenosquamous carcinoma ranged from 1.12 to 22.42 months (median 4.41 months) which is shorter than those (6.51)adenocarcinoma months). [12] Treatment with multidisciplinary approach intraoperative including surgery, radiotherapy and locoregional reported to chemotherapy have been improve survival and to inhibit local recurrence and metastasis to liver. [13]

CONCLUSION

Adenosquamous carcinoma of the pancreas is a rare variant of exocrine pancreatic tumors. This tumor has poorly understood pathophysiology and has aggressive behavior when compared adenocarcinoma. Procore endoscopic ultrasound needle for FNA biopsy may be helpful for early diagnosis as aggressive therapy should be given due to its poor prognosis

Acknowledgement: None

Conflict of Interest: None

Source of Funding: None

REFERENCES

- Boyd CA, Benarroch-Gampel J, Sheffield KM, Cooksley CD, Riall TS. 415 patients with adenosquamous carcinoma: a population – based analysis of prognosis and survival. J Surg Res.2012;174:12-19
- 2. Borazanci E, Millis SZ, Korn R et al. Adenosquamous carcinoma of pancreas: molecular characterization of 23 patients along with a literature review. World J Gastrointest Oncol.2015;7:132-140
- James A.Madura, Benjamin T. Jarman, Michael G. Doberty, Moo-Nahm Yum, Thomas J. Howard. Adenosquamous carcinoma of pancreas. Arch Surg.1999; 134:599-603
- 4. Helene Del Arce, Camilla Chakiba-Brugere, Laura Salabert and Dominique Bechade. Adenosquamous carcinoma of pancreas.

- Clinical Medicine Insights:Oncology. 2019; 13:1-4
- 5. Kardon DE, Thompson LD, PrzygodzkiRM, Heffers CS. Adenosquamous carcinoma of the pancreas: a clinicopathologic series of 25 cases. Mod Pathol:2001;14:443-451
- 6. Trikudanathan G, Dasanu CA. Adenosquamous carcinoma of the pancreas: a distinct clinicopathologic entity. South Med J.2010;103:903-910
- 7. Simone CG, Zuluaga Toro T, Chan E, Feely MM, Trevino JG, Georg TJ Jr. Characteristics and outcomes of adenosquamous carcinoma of the pancreas. Gastrointest Cancer Res.2013;6:75-79
- 8. Yeung V, Palmer JD, Williams N, et al. Adenosquamous carcinoma of the pancreas in patient with BRCA2 mutation: a case report. Case Rep Pancreat Cancer.2015; 1:22-25
- 9. Kuji I, Sumiya H, Taki J, et al. Intense Ga-67 uptake in adenosquamous carcinoma of the pancreas. Ann Nucl Med.1997:11:41-43
- 10. De Moura DTH, Coronel M, Chacon DA, et al. Primary adenosquamous carcinoma of the pancreas: the use of endoscopic ultrasound guided- fine needle aspiration to establish a definitive cytologic diagnosis. Rev Gastroenterol Peru.2017;37:370-373

- 11. Strand DS, Jeffus SK, Squer BG, Wong AY, Stelow EB, Shami VM. EUS— guided 22-gauge fine-needle aspiration versus core biopsy needle in the evaluation of solid pancreatic neoplasms. Diagn Cytopathol. 2014;42:751-758
- 12. Hsu JT, Chen HM, Wu RC, Yeh CN, Yeh TS, Hwang TL, Jan YY, Chen MF. Clinicopathologic features and outcomes following surgery for pancreatic adenosquamous carcinoma. World J Surg Oncol.2008;6:95-10.1186/1477-7819-6-95
- 13. Yamaue H, Tanimura H, Onishi H, Tani M, Kinoshita H, Kawai M, Yokoyama S, Uchiyama K. Adenosquamous carcinoma of pancreas: successful treatment with extended radical surgery, intraoperative radiation therapy, and locoregional chemotherapy. Int J Pancreatol.2001;29:53-58

How to cite this article: Shanthi Vissa, Rukmangadha Nandyala, Siva Kumar Vulavala et.al. Adenosquamous carcinoma of head of the pancreas: a case report. *International Journal of Research and Review*. 2022; 9(10): 12-15. DOI: https://doi.org/10.52403/ijrr.20221002
