# Utility of Homoeopathy as an "Add-On" Therapy, in the Management of Acute Adenoviral Conjunctivitis; An Evidence Based Case Report

## Dr. Ambala Sriharitha

Associate Professor, Department of Homoeopathic Materia Medica, MNR Homoeopathic Medical College and Hospital, Fasalwadi, Sangareddy, Telangana

DOI: https://doi.org/10.52403/ijrr.20230863

#### **ABSTRACT**

"Pink eye" or "eye flu", a highly contagious acute "adenoviral conjunctivitis", is currently an outbreak in India. It is not a life-threatening disease, yet it involves the most important organ "eye", so people rush to the hospitals seeking treatment. Any acute disease can be effectively treated with Homoeopathy. It minimizes the suffering period and helps the patient to recover speedily. This article highlights the utility of Homoeopathy as an "add-on" therapy in the treatment of acute adenoviral conjunctivitis with an evidence-based case report.

*Key words:* Pink Eye, Eye Flu, Adenoviral Conjunctivitis, Homoeopathy, Add-on Therapy

#### INTRODUCTION

Adenoviral conjunctivitis is most common eye infection worldwide. This is highly contagious infection, and known to have greatest epidemic potential. Transmission of the disease is by droplets of infected body fluids, primarily by tears or respiratory secretions and by fomites on towels, eye glasses, door knobs, soaps, etc.

Signs and Symptoms: Infected persons presents with conjunctival hyperemia of bulbar and palpebral conjunctiva, follicular reaction in palpebral conjunctiva, chemosis (conjunctival edema), ocular itching and irritation, epiphora (excessive lachrymation), watery or yellow discharge from eye, photophobia, and foreign body

sensation. Systemic symptoms include fever, headache, fatigue, pre auricular lymph adenopathy. The infection first starts in one eye, and spreads to other eye in 70% cases, but in milder form.

### **General management:**

If infection is present, patient should isolate himself to prevent spread of infection to others. Touching and rubbing the eye, sharing the personal items with others, contact lenses are to be avoided. Hot fomentation can be applied to the eye for relief of pain. Consult the physician and use medication/eye drops till symptoms subside.

Homoeopathic management: As adenoviral conjunctivitis effects "eye" the most sensitive and important organ, and is very fast in its spread, many people opt for allopathic treatment, to prevent risk of damage to eye. Even though Homoeopathy is not opted as primary line of treatment for this disease, it can be opted as an "add on" therapy for limiting the course of disease and for fast recovery.

The following are the remedies occupy front grid on repertorising common symptoms of the disease→ Belladona, Apis, Euphrasia, Argentum Nitricum, Kali Bic, Rhustox, Hepar Sulph, Mercsol, Arnica, Crotalus Horridus, Phosphorus.

# **Repertory sheet:**



CASE REPORT: A female patient, house wife, of age 30 yrs visited OPD on 27.7.2023, with swelling and inflammation of left eye. Her husband got viral conjunctivitis 2 days back, being in same house, patient also contracted with infection. There was swelling of left upper eyelid on waking up in the morning on 25.7.2023. Eye was dry with little redness.

Next day there is stitching pain in the right eye. The redness gradually increased and became severe within 1 day. There is little Lacrimation. Patient used same eye dropper for both the eyes, instead of separate eye dropper bottles for each eye, the infection has spread to right eye also. Patient started antibiotics from day one, but did not find much relief so visited Homoeopathic OPD.

Location	Sensation	Modality	Concomitant/Accompaniment
Left eye → then	Swollen left upper eye lid	> Washing eyes with Hot water and	Irritability++
right eye	↓	hot fomentation	·
Since 2 days	Redness and stitching pain of the left		
Continuous	eye- conjunctiva		
Progress- fast	Slight Lacrimation		
	Slight		
	Slight yellow sticky mucus from the		
	eye •		
	Pain in right eye also		

**Treatment history:** Allopathic  $R_x \rightarrow$  Moxifloxin (0.5%) eyedrops, Loterprednol (5mg) 4 times per day, Moxifloxacin (0.5% W/W) ointment once at bed time, started since the beginning of the complaint.

Generals- Appetite good. Hunger present, no change. Thirst –less, 1-2 lts per day, Bowels regular, Urine – Normal, 4-5 times per day, clear, non-offensive. Sleep-wanted to lie down always since the complaint, doesn't want to do any work, and feeling irritable. Perspiration slightly increased, non-offensive, wanted fanning always. Feeling hot.

**Examination findings:** Vitals: Normal, no fever. Heart rate, respiratory rate, pulse rate – normal.

<u>Left eye:</u> swollen upper eye lid, and diffuse congestion of conjunctiva, dryness present. Little slight yellow pus discharge is seen. Right eye: moderate congestion. No

<u>Right eye:</u> moderate congestion. No lacrymation.

In both eyes Ocular movements, ocular alignment, cornea, iris, pupil- appeared normal

**Acute Totality:** Boger's approach: swollen eyelid, congestion of the conjunctiva, stitching pain, thirstless, feeling hot, wanted fan.

**First prescription:** Apis was selected as an acute prescription, in 200 potency, TID.

## **Prescription and Follow-up table:**

Date	Symptoms	Prescription	Allopathic R <sub>x</sub>
27.7.2023	Eye infection, Swollen eyelid, congestion of the	Apis 200 3 Doses TID.	Moxifloxin eyedrops,
	conjunctiva, stitching pain, thirst less, irritability.		Loterprednol eye drops QID
	Wants fan, feeling hot.		continued.
			Moxifloxacin ointment at night.
28.7.2023	Swelling and pain slightly reduced. Redness	Kali carb 200 one dose, followed by	Moxifloxin eyedrops,
	intense, slight lachrymation, stitching pain is present.	Euphrasia 200 frequent doses, hourly.	Loterprednol eye drops QID continued.
			Moxifloxacin ointment
			stopped.
29-7-2023	Slight relief of complaint on left side. right eye	Rhustox 200 frequent doses. Once	Stopped Allopathic Rx.
	also started with slight pain and swelling >> very	in half an hour.	Euphrasia eye drops QID.
	hot applications		
30.7.2023	Better with the complaints. Swelling reduced.	Arnica 200, frequent doses, Once	Euphrasia eye drops QID.
	Redness is intense, in both eyes, but right side is more. No other complaints.	every hour.	
1.8.2023	Redness and slight swelling is present, more at	Kali carb 200 one dose followed by	Stopped Euphrasia eye drops.
	morning after waking.	Arnica 200, frequent doses, Once	
		every hour.	
2.8.2023	Swelling reduced, redness slightly better.	Arnica 200 frequent doses, Once	
		every hour.	
3.8.2023	Feeling better but redness is present	Arnica 200 frequent doses, Once	
		every hour.	
4.8.2023	Redness slightly reduced than previous day.	Arnica 200 TID	
5.8.2023	Redness reduced.	Arnica 200 TID	

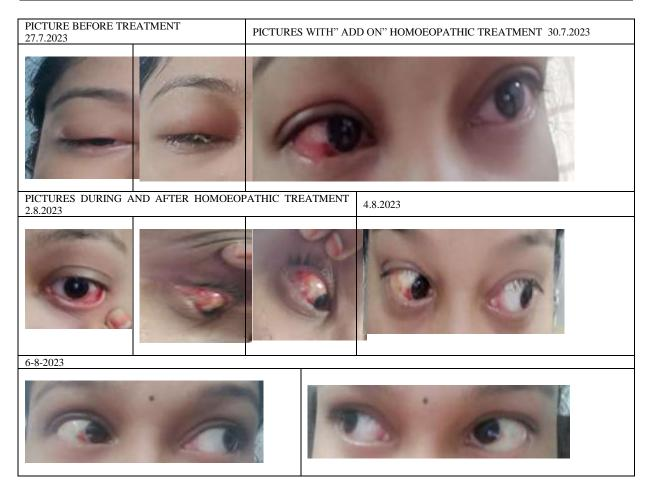

# **DISCUSSION AND CONCLUSION**

Acute case may need frequent repetition and change of remedies based on symptoms expressed by vital force. In this case also the remedies were selected and frequently changed based on presentation of symptoms by patient time to time. Apis, Kalicarb, Euphrasia, Arnica helped in improving the symptoms of the patient. After giving Euphrasia internally, there is marked improvement in the case, so all allopathic eye drops were stooped, and externally euphrasia eye drops were started. Arnica absorbing the congestion in (ecchymosis) which was very intense in left eye, can be evidently seen in the picture. In 20 other cases in OPD, it is observed that marked improvement there is Euphrasia. In 14 cases at OPD Arnica helped in absorbing residual congestion after suffering with conjunctivitis. Hence Homoeopathy can be used as "an-add" on treatment for pink eye to decrease the suffering period of patient.

**Declaration by Authors Acknowledgement:** None **Source of Funding:** None

**Conflict of Interest:** The authors declare no conflict of interest.

#### REFERENCES

- 1. ALLEN H. C., Keynotes and Characteristics of Material Medica with Nosodes, sixth edition reprint 1982, B. Jain publishing company, New Delhi.
- 2. BOERICKE WILLIAM., *Pocket Manual of Homeopathic Materia Medica*, 9th edition, second reprint, B. Jain Publishers Pvt. Ltd, New Delhi.
- 3. BOGER C. M., A Synoptic Key of the Materia Medica, Edition, 2007, B. Jain Publishers Pvt Ltd, New Delhi.
- 4. CHOUDHURI N. M., A Study on Materia Medica, revised and augmented edition, 2001, B. Jain publishers Pvt Ltd, New Delhi.
- 5. CLARKE J. H., *Dictionary of Practical Materia Medica*, Reprint edition 2000, B. Jain publishers Pvt Ltd, New Delhi.

- KHURANA. A.K., Comprehensive Ophthalmology with Complementary Logbook-cum-Practical Manual, Paperback
  11 February 2022, 8th edition, Jaypee Brothers Medical Publishers.
- 7. MURPHY ROBIN., *Homeopathic Remedy Guide*, second Edition Jan-2000, IBPP, New Delhi.
- 8. PHATAK S. R., *Materia Medica of Homoeopathic Medicines*, second edition, B. Jain Publishers Pvt Ltd, New Delhi.
- 9. SCHROYENS F., synthesis repertory, version 9.1, published in 2008, B. Jain Publisher Pvt Ltd, New Delhi.
- 10. TYLER M. L., *Tyler's Pointers to The Common Remedies*, B. Jain Publisher Pvt Ltd, New Delhi, August 2002.
- 11. VAN WOENSEL.E., Radar keynotesversion-4, characteristics and peculiarities, A compiled Materia Medica.
- 12. VERMEULEN F., Concordant Materia Medica, 1997 IBPP, New Delhi.
- 13. VERMEULEN F., Prisma, The Arcaa of Materia Medica Illuminated- Similars and Parallels between Substance and Remedy, Haarlem (Netherlands): Emryss Bv Publishers (1st edition) 2002.
- 14. https://www.healthline.com/health/eye-health/adenoviral-conjunctivitis
- 15. https://eyewiki.aao.org/Epidemic\_Keratoco niunctivitis
- 16. https://www.optometrytimes.com/view/how -manage-adenoviral-conjunctivitis

How to cite this article: Ambala Sriharitha. Utility of homoeopathy as an "add-on" therapy, in the management of acute adenoviral conjunctivitis; an evidence based case report. *International Journal of Research and Review*. 2023; 10(8): 494-497.

DOI: https://doi.org/10.52403/ijrr.20230863

\*\*\*\*\*