Diagnosis Challenge of Neurocysticercosis in the Rural Area

Indra Pramnaasari

Department of Neurology / Prof. Dr. WZ Johannes General Hospital, Kupang, East Nusa Tenggara, Indonesia

DOI: https://doi.org/10.52403/ijrr.20230218

ABSTRACT

Neurocysticercosis (NCC) is caused by infection with the larvae of Taenia solium and is the leading preventable cause of adult-onset seizure worldwide. The most common route of transmission is by ingestion of T. solium eggs through the fecal-oral route. Common causes of this infection include consuming undercooked food, especially pork, water contaminated with T. solium or uncooked vegetables as well as poor hygiene habits. Epilepsy is the most common clinical manifestation of 70-90% in endemic areas. The case of a 45-years-old woman with history of 4 minutes episode of tonic-clonic seizure 30 minutes before go to the emergency department (ED). There is a history of 2 weeks of progressive headache and fevers with 3 day of acutely worsening headache, nausea and vomiting. Approximately 4-6 weeks earlier, the patient had begun to experience mild headache and fatigue. She was born and lived in East Nusa Tenggara and work as a farmer in Kupang. On physical examination, the patient had Babinski pathology reflexes is positive in left lower extremity. Patient have been head CT-Scan with contrast. Patients were treated with Albendazole, dexamethasone, phenytoin and omeprazole.

Keywords: Neurocysticercosis, diagnosis, rural area

INTRODUCTION

Neurocysticercosis (NCC) is caused by larval infection with *Taenia solium* and is a major preventable cause of stroke in adults worldwide. The most common route of infection is ingestion of *T. solium* eggs via the fecal-oral route. Common causes of this infection include consumption of

undercooked food, especially pork, water contaminated with T. solium, consumption of undercooked vegetables, and poor practices.¹ Humans become hygiene 'accidental' intermediate hosts after consuming the parasite eggs, most often through food or water contaminated by infected human faeces. The larvae can encapsulate anywhere in the body, but are most commonly found in the muscles, eves or brain. The larvae invade the nervous system causing NCC, the most severe form of the disease.² NCC is considered a worldwide public health problem and is not limited to endemic areas such as India, Latin America, Southeast Asia, China and Nepal.¹

CASE PRESENTATION

A 45-years-old woman with history of 4 minutes episode of tonic-clonic seizure 30 minutes before go to the emergency department (ED). There is a history of 2 weeks of progressive headache and fevers with 3 days of acutely worsening headache. nausea and vomiting. Approximately 4-6 weeks earlier, the patient had begun to experience mild headache and fatigue. At the time of presentation, the headache was throbbing in nature and localised to the right posterior head. She denied visual changes, hallucinations, focal weakness, problems with coordination and difficulties with ambulation. The patient had no history of epilepsy, chronic cough, chronic diarrhea, weight loss or decreased appetite and had no history suggestive of diabetes, hypertension or tuberculosis. She was born and lived in East Nusa Tenggara and work as a farmer in Kupang. She had not recently consumed raw or undercooked foods.

On physical examination, the patient was alert, conscious and cooperative, with a Glasgow coma scale of 15/15. Her temperature was measured at 36.7°C, heart rate was 75 bpm and blood pressure was normal. Neurological and fundoscopic examinations were normal, with no signs of meningeal irritation. Cranial nerves were intact, motor strength: within normal limits, sensory within normal limits, physiological reflexes within normal limits and Babinski reflexes is positive in left lower extremity. Sensory examinations were normal.

Initial laboratory evaluation revealed a white cell count (WCC) of 8.4×109 cells/L with neutrophilic predominance (6.19×109) cells/L), normal eosinophil count (0.08×109 cells/L) and normal basophils count (0.04×109 cells/L). Haemoglobin was 12.9 g/dL, sodium 140 mmol/L, serum creatinine 0.64 mg/dL and urea nitrogen was 13 mg/dL. Chest X-ray and electroencephalography study were normal. The patient refused to receive a lumbar puncture. An initial head CT contrast revealed abnormal hyperdense lesion with multiple calcification density in the right thalamus with the largest size being 1.2 cm which looks stung with contrast enhancement.

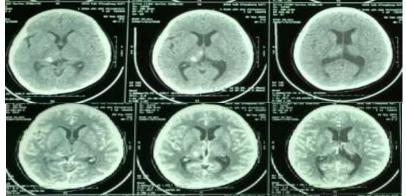

Figure 1. Head CT scan

Treatments for this patient is infusion NaCl 0.9% 1500mg/24 hours. albendazole 15mg/kg/day for 2 weeks, phenytoin injection 3x100mg for the seizure, dexamethasone injection 3x10mg and omeprazole injection 2x40mg. The author reports a case of NCC from East Nusa Tenggara who presented with generalized tonic-clonic seizure. This case argues that NCC should be considered as a differential diagnosis in patients presenting with seizures, even if the patient does not have initial symptoms indicative of NCC and resides in an area where the condition is rarely reported, and especially if the patient is from a disease-endemic country.

DISCUSSION

NCC is the most common brain parasitic infection, with an increasing prevalence outside endemic areas such as Latin America, Asia, and sub-Saharan Africa.² Neurocysticercosis is the most common helminthic infection of the central nervous system worldwide and contributes to 30% of epilepsy in endemic countries. Common causes of this infection include eating undercooked food, especially pork, water contaminated with T. solium or undercooked vegetables, and poor hygiene habits.¹ Notably, there is significant variability among the stages of cyst development in NCC patients who are asymptomatic.³ Calcified lesions of NCC, which often develop late in the disease, are more likely to be associated with seizures than any other larval stage.⁴ Although the mechanism underlying convulsions in NCC is still poorly understood, it has been hypothesized that these seizures are related to the inflammatory response associated with cystic degeneration.⁴

Recognition of NCC in the acute setting is complicated by clinical polymorphisms and the incubation period after exposure, which can persist for many years. This case highlights the diagnostic challenge associated with this emerging infection, which can manifest outside of endemic regions without a clear exposure history.

Most cases of NCC are asymptomatic; however, the clinical presentation can be very variable depending on the number, location and size of calcified cysts. The patient's immune status also plays a role in presentation the clinical of NCC. Convulsions were considered the most common presentation, followed by severe and persistent headache.⁵ Focal neurological signs typically follow a subacute course similar to other space-occupying lesions. Less commonly, acute focal deficits can occur when inflammatory changes in penetrating arteries result in ischaemic stroke.⁶ Signs of increased ICP occur in over 10% of patients. All other manifestations, including chronic meningitis, encephalitis, vision changes, nerve root pain, or sensory changes, occurred in <10% of patients.⁷ In this patient's case, her history of seizures and episodic headache could be attributed to parenchymal lesions distal to the NCC, particularly from neuroimaging calcifications. In addition, cyst calcification, which produces periungual edema, can significantly affect the duration of infection. The form of NCC varies in severity depending on the location of the lesion (intraventricular, subarachnoid or spinal).⁸ The subarachnoid larva, responsible for a rare but serious form of the disease, may have a typical scolex form or a less obvious racemose form, consisting of multiple agglomerated membranes. The giant form may consist of a cluster of sacs and membranes or a single large cyst, usually located in a sylvian fissure.⁸ Established methods for the diagnosis of NCC include detailed clinical examination, serologic testing, and neuroimaging. Each method has advantages and disadvantages, some of which are more effective in diagnosing NCC infections at different stages (cystic, cystic calcification).

Definitive classification provided by Del Brutto et al. (Table 1), and Carpio et al. (Table 2).^{9,10}

- Petroletation
 Petrole adies is neuralimaging attenta statuctive hydrocephalus (symmetric or asymmetric) or abnormal hisnocimient of basiel loptomeninges Slinical/exposure criteria ajor Evidence of lesions highly suggestive of neurocysticerocets on neuroimaging studies Positive serum immunoblot for the detection of anticysticeral antibodies or cysticeral antigens by well-standardized immunological mate eta solution of intracranial cystic lesions after therapy with albendazole preziquantal contanacus resolution of single small enhancies lesions or preziquentel Spontaneous resolution of single small enhancing lesions Qualicercosis outside the central nervous system Evidences of contact with 7 se/Aym inflection nor Bystenos of lesions compatible with neurosysticercosis on neuroimaging euroimaging researce of olinical manifestations suggestive of neurocysticerocele sative CSMF ELIBA for the detection of entrepatiened entilizations or ystoceral antigene Vidence of cysticerosele outside the central nervoue system Sidences of cysticerosele outside the an energy where system sidences of cysticerosele outside the entrel nervoue system sidences of cysticerosele outside the central nervoue system sidences of cysticerosele outside the central nervoue system sidences of cysticerosele outside the second of the central nervoue system sidences of central second of the central nervoue system sidences of central second of the central nervoue system second of the central second of the central nervoue system second of the central second of the central nervoue system second of the central second of the central nervoue system second of the central second of the central nervoue system second of the central second of the central nervoue system second of the central second of the central nervoue system second of the central second of the central nervoue system second of the central second of the central nervoue system second of the central second of the central nervoue system second of the central second of the central nervoue system second of the central se Individuals coming from or living in an area where cysticerocele is endemic Flatory of travel to classes-endemic areas Suberos of hausehold contact with *7. sollum* infection egress of diagnostic certainty efficies ve small of one absolute oriterion ence of two major plus one minor and one epidemiological criteria major neuroimaging criteria plus env clinical/expecture criteria major sure one confirmative neuroimaging criteria plus env al/exposure criterion plus two clinical/expecture criteria (including at major criterion plus two clinical/expecture criteria (including at erre major clinical/expressive offention) together with the exclusion her pathetegies producing emiliar neuroimaging findings ale errors of one major neuroimaging plus (we minor ofinical/exposure ta
- resence of one major neuroiminging plue two minor olinioal/orporune riberia resence of one major plus one minor and one epidemiological riberian
- on mes of three minor and one epidemiological offerion minor neuroimaging offeria plus at least one major alfaeposture offeria

```
itic criteria from 2001 (in black) and changes from Del Brutto et al. (21) (in red),
moved ar deleted from the original are in blas. CSR; cerébrosphral Buid; ELSIA,
Unided ferminarestated associates
```

Table 1. Diagnostic criteria by Del Brutto [6]

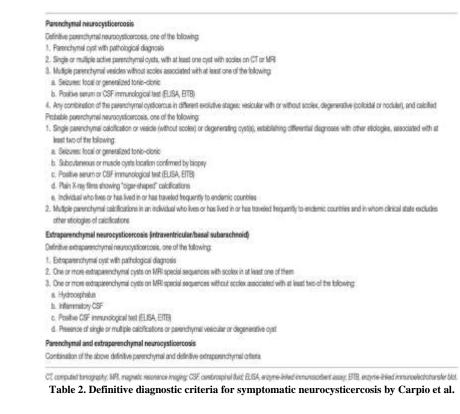

A definitive diagnosis is rarely achieved and is only made by autopsy, biopsy, or visualization of the scolex specifically on imaging.⁵ In most endemic countries, CT is done and is usually diagnostic, although it may miss posterior fossa lesions. MRI is more sensitive than CT in detecting scolex and in diagnosing extraparenchymal NCC. It can sometimes miss small calcified lesions.¹¹ Neuroimaging can determine the location and stage of the lesion. The appearance of parenchymal cysts progresses from no enhancement (if the lesion is alive with little host inflammatory response) to enhancement (when the ring cvst degenerates and activates an immune response) nodules. calcified to or completely gone.⁵ CT is more sensitive for the most common lesions (calcifications) and is more widely available in endemic countries, but MRI is more sensitive for all non-calcified forms of the disease.

There are four main stages (also known as Escobar's pathological stages) : vesicular stage, colloidal vesicular stage, granular nodular stage, nodular calcified stage. vesicular stage, colloidal vesicular stage, granular nodular stage are 3 active stages of NCC and the calcified nodular stage is an vesicular inactive stage. In the stage, parasite (scolex) is viable with intact membrane and therefore no host reaction. In the colloidal vesicular stage, parasite dies within 4-5 years, untreated or earlier with treatment and the cyst fluid becomes turbid. As the membrane becomes leaky edema surrounds the cyst. This is the most symptomatic stage. In the granular nodular stage, edema decreases as the cyst retract further; enhancement persists. The nodular calcified is end-stage quiescent calcified cyst remnant with no edema.¹² Serological methods can detect specific

anti-T. solium antibodies or T. solium antigens in blood, urine, and CNS.¹³ The enzyme-linked immunoelectrotransfer blot (EITB) is preferred due to the high specificity (100%) and sensitivity (94-100%), if performed on serum. The EITB has much lower sensitivity for calcified cysts, particularly if a single lesion is present.⁶ Another test that can be used is enzyme-linked immunosorbent assav (ELISA) detection of T. solium antibodies using crude or purified parasitic antigen extracts uses IgG as the target

immunoglobulin; however, Ab-ELISAs generally have a lower specificity and sensitivity of EITB.¹⁴ In this patient, the diagnosis of NCC depends on brain imaging, which is expensive where there is no magnetic resonance imaging device (only CT scan) and patient do not have access to this examination. The head CT contrast of this patient shows us that is in the nodular calcified stage. As for the serology, the family and the patient refuse to receive lumbar puncture.

The goals of treatment for NCC include control of symptoms, eradication of parasites with antiparasitic drugs, and reduction of host inflammation. Seizures are typically responsive to first line antiepileptic (phenytoin. carbamazepine drugs or valproic acid).⁹ The ideal duration of seizure prophylaxis is unknown, but expert consensus recommends treatment for at least 2 years after the last seizure, followed by dose reduction (except in patients with patient has a self-healing lesion without calcification).¹⁵ Other therapies to consider for symptom relief include antiinflammatory drugs, analgesics, and agents or interventions to control intracranial hypertension. Albendazole (at 15 mg/kg/day by mouth for 8-15 days) is slightly more efficacious than praziquantel (at 50-75 mg/kg/day by mouth for 15 days).¹⁵ The ideal treatment regimen for a single lesion remains unclear, but antiparasitic therapies appear to slightly improve radiographic imaging and reduce seizure recurrence.¹⁶ Experts recommend adjuvant corticosteroid therapy, a practice supported by preliminary studies showing that it reduces the recurrence of attacks and increases the resolving.¹⁷ likelihood of lesions Dexamethasone (0.1 mg/kg/day) is the firstline treatment, initiated 1 day before antiparasitic therapy and continuing for 1-2weeks followed by a slow tapering off.¹⁸

Declaration by Authors

Ethical Approval: Not Applicable Acknowledgement: None Source of Funding: None **Conflict of Interest:** The authors declare no conflict of interest.

REFERENCES

- World Health Organization. Geneva: Switzerland; c2019. Available from: https://www.who.int/news-room/fact-sheets/ detail/taeniasis-cysticercosis. [Last accessed on 2019 Nov 03, Last updated on 2019 Jun 18, 23].\
- 2. Cantey PT, Coyle CM, Sorvillo FJ, et al. Neglected parasitic infections in the United States: cysticercosis. Am J Trop Med Hyg 2014;90:805–9.
- 3. Del Brutto OH, Arroyo G, Del Brutto VJ, Zambrano M, Garcia HH, 2017. On the relationship between calcified neurocysticercosis and epilepsy in an endemic village: a large-scale, computed tomography–based population study in rural Ecuador. Epilepsia58: 1955–1961.
- Mwape KE, Blocher J, Wiefek J, Schmidt K, Dorny P, Praet N, et al. Prevalence of neurocysticercosis in people with epilepsy in the Eastern province of Zambia. PLoS Negl Trop Dis 2015;9:e0003972.
- Alshamrani FJ, Alsulaiman A, Shareefi GF, Turkistani AN. A Case Report of Intraparenchymal Neurocysticercosis in a Postpartum Female in Saudi Arabia. Saudi J Med Med Sci. 2020 Jan-Apr;8(1):60-63. doi: 10.4103/sjmms.sjmms_65_18. Epub 2019 Dec 23. PMID: 31929781; PMCID: PMC6945319.
- Bock M, Garcia HH, Chin-Hong P, Baxi SM. Under seize: neurocysticercosis in an immigrant woman and review of a growing neglected disease. BMJ Case Rep. 2015 Dec 18;2015:bcr2015212839. doi: 10.1136/bcr-2015-212839. PMID: 26682841; PMCID: PMC4691866.
- Carabin H, Ndimubanzi PC, Budke CM, et al. Clinical manifestations associated with neurocysticercosis: a systematic review. PLoS Negl Trop Dis 2011;5:e1152.
- 8. Figueroa JJ, Davis LE, Magalhaes A. Extraparenchymal neurocysticercosis in Albuquerque, New Mexico. J Neuroimaging 2011;21:38–43.
- Del Brutto OH, Nash TE, White AC, Rajshekhar V, Wilkins PP, Singh G, et al. Revised diagnostic criteria for neurocysticercosis. J Neurol Sci. (2017) 372:202–10. doi: 10.1016/j.jns.2016.11.04

- Carpio A, Fleury A, Romo ML, Abraham R, Fandiño J, Durán JC, et al. New diagnostic criteria for neurocysticercosis: reliability and validity. Ann Neurol. (2016) 80:434– 42. doi: 10.1002/ana.24732
- Singhi P. Neurocysticercosis. Ther Adv Neurol Disord. 2011 Mar;4(2):67-81. doi: 10.1177/1756285610395654. PMID: 21694805; PMCID: PMC3105614.
- 12. Gaillard F, Yap J, Bell D, et al. Neurocysticercosis. Reference article, Radiopaedia.org (Accessed on 23 Jan 2023) https://doi.org/10.53347/rID-1724
- Bustos JA, Rodriguez S, Jimenez JA, Moyano LM, Castillo Y, Ayvar V, et al. Detection of Taenia solium taeniasis coproantigen is an early indicator of treatment failure for taeniasis. Clin Vaccine Immunol. (2012) 19:570–3. doi: 10.1128/CVI.05428-11
- 14. Carod JF, Randrianarison M, Razafimahefa J, Ramahefarisoa RM, Rakotondrazaka M, Debruyne M, et al. Evaluation of the performance of 5 commercialized enzyme immunoassays for the detection of Taenia solium antibodies and for the diagnosis of neurocysticercosis. Diagn Microbiol Infect

Dis. (2012) 72:85–9. doi: 10.1016/j.diagmicrobio.2011.09.014

- 15. Garcia HH, Nash TE, Del Brutto OH. Clinical symptoms, diagnosis, and treatment of neurocysticercosis. The Lancet Neurol 2014;13:1202–15.
- 16. Singh G, Rajshekhar V, Murthy JM, et al. A diagnostic and therapeutic scheme for a solitary cysticercus granuloma. Neurology 2010;75:2236–45.
- 17. Cuello-García CA, Roldán-Benitez YM, Pérez-Gaxiola G, et al. Corticosteroids forneurocysticercosis: a systematic review and meta-analysis of randomized controlled trials. Int J Infect Dis 2013;17:e583–92.
- Nash TE, Mahanty S, Garcia HH. Corticosteroid use in neurocysticercosis. Expert Rev Neurother 2011;11:1175– 83.trials. Int J Infect Dis 2013;17:e583–92.

How to cite this article: Indra Pramnaasari. Diagnosis challenge of neurocysticercosis in the rural area. *International Journal of Research and Review*. 2023; 10(2): 135-140. DOI: *https://doi.org/10.52403/ijrr.20230218*
